A. Khalil

Femme de 27 ans, enceinte de 28
SA

Crise d'épilepsie partielle suivie par
une crise d'épilepsie généralisée











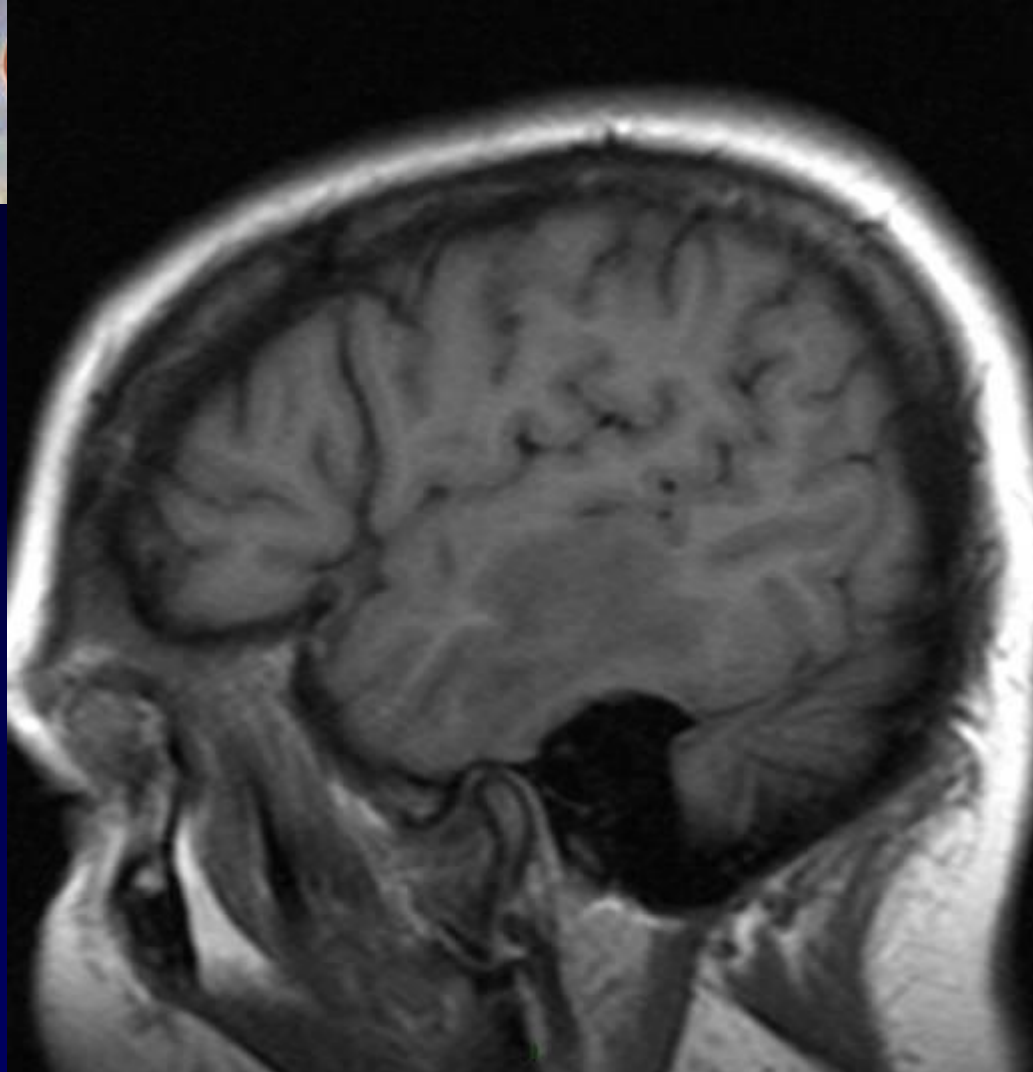

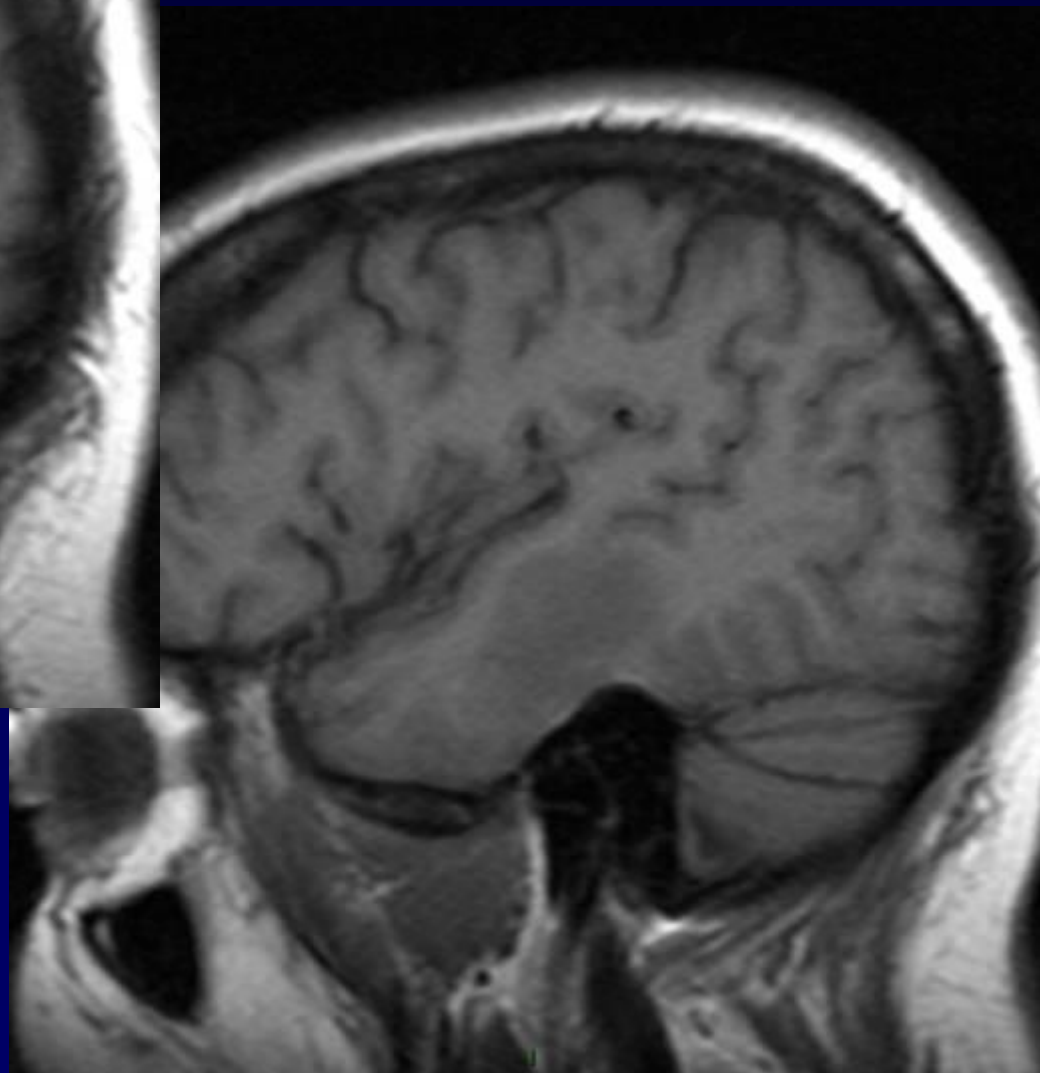

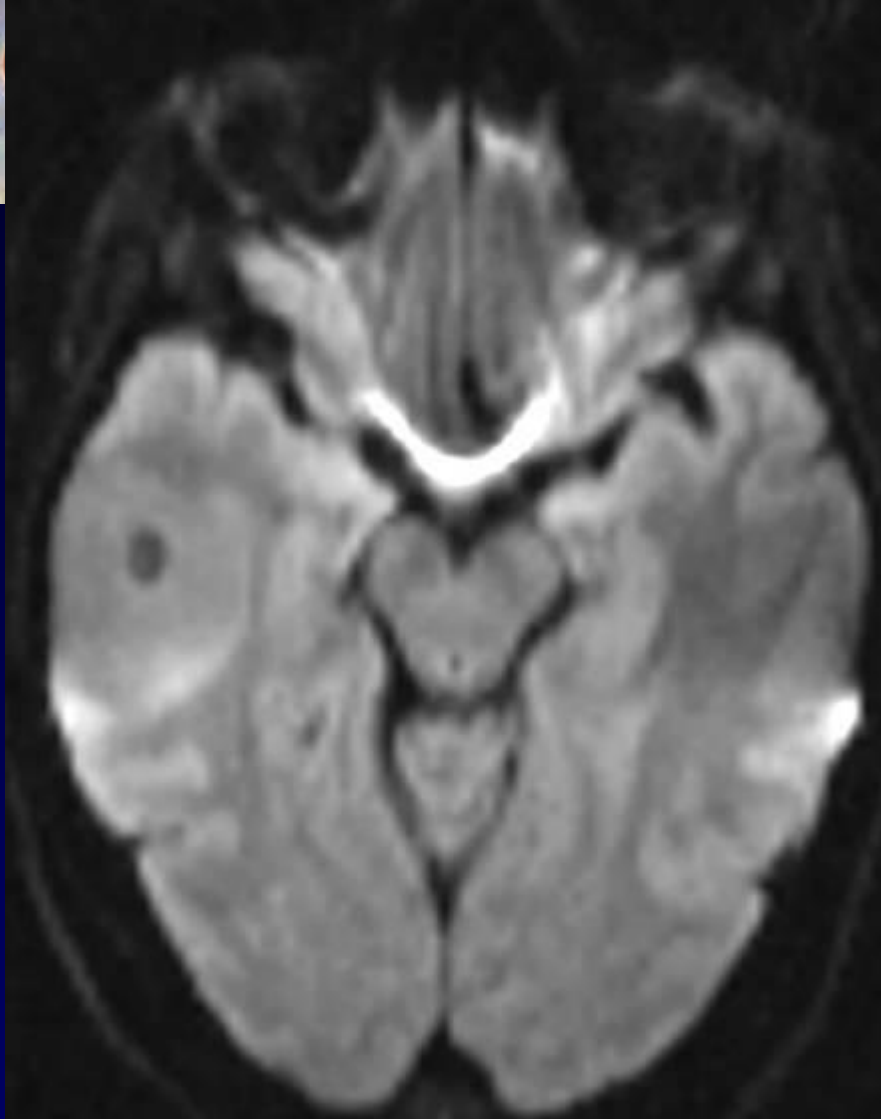

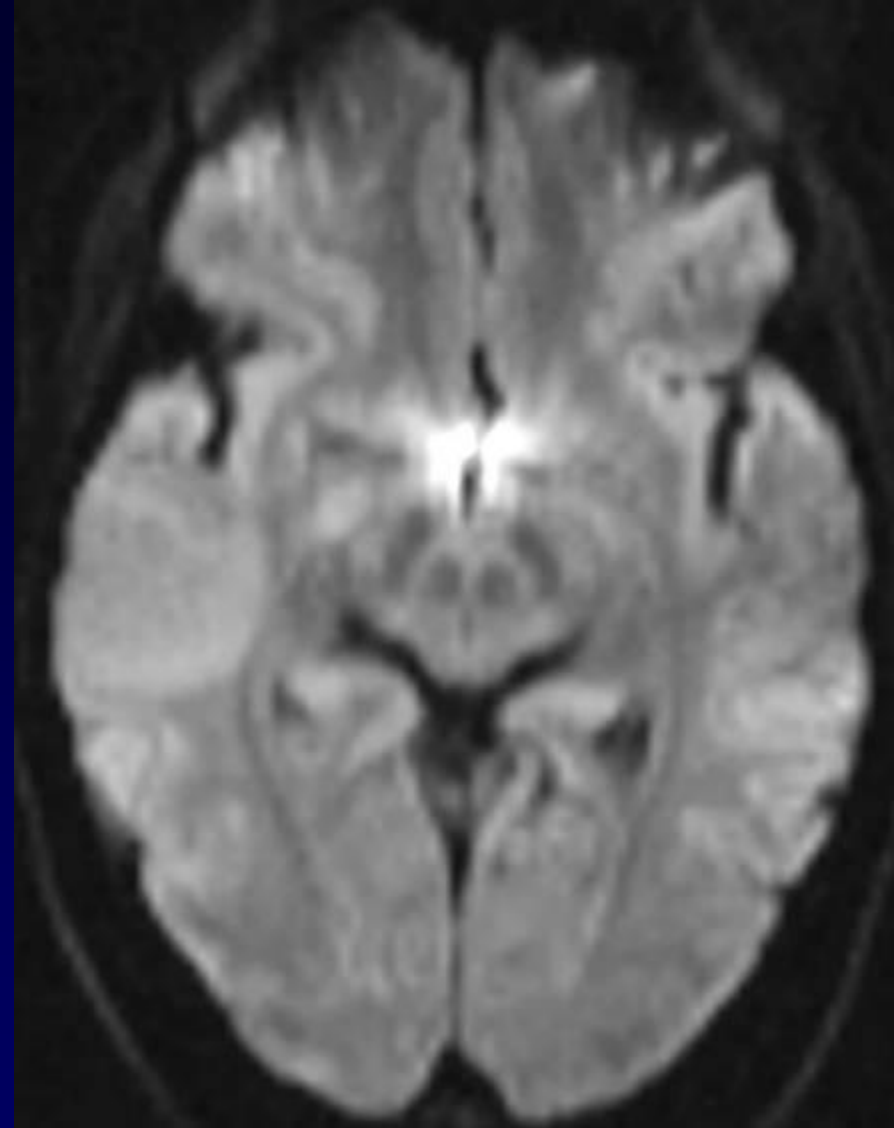

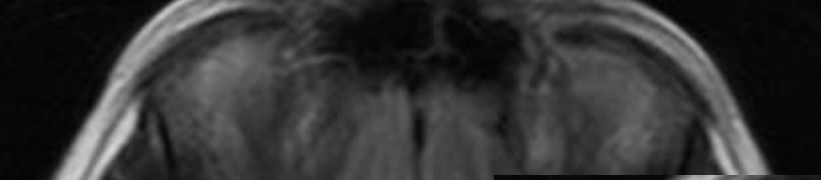

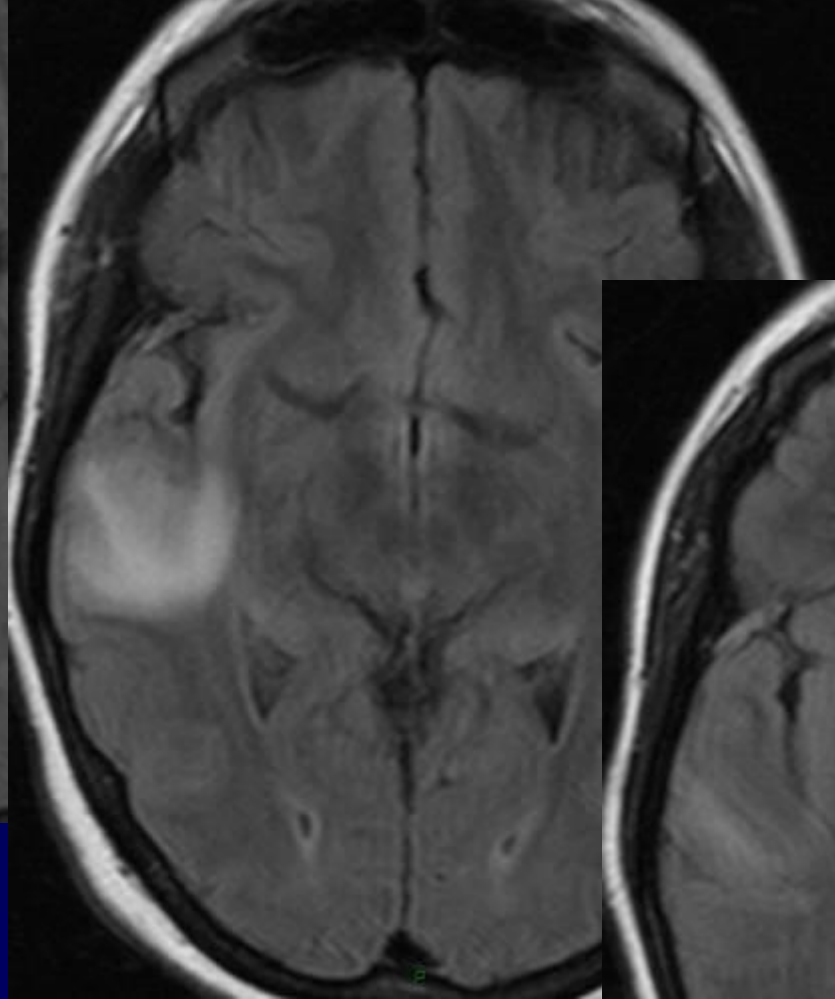

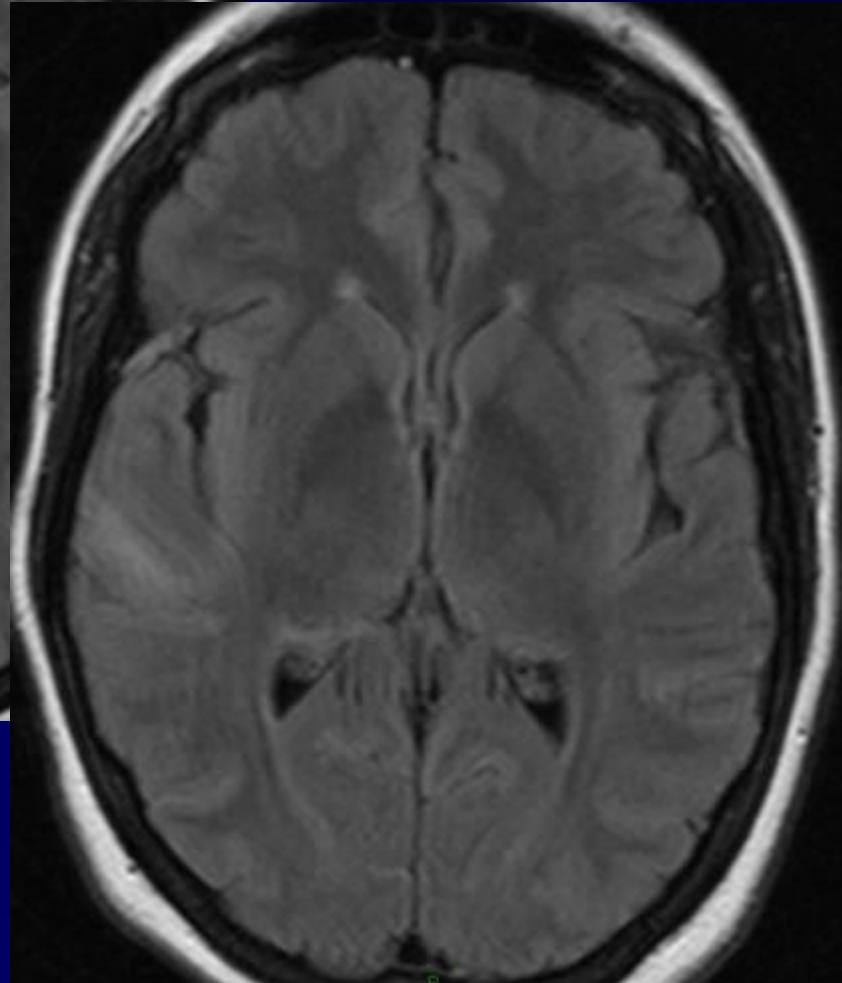

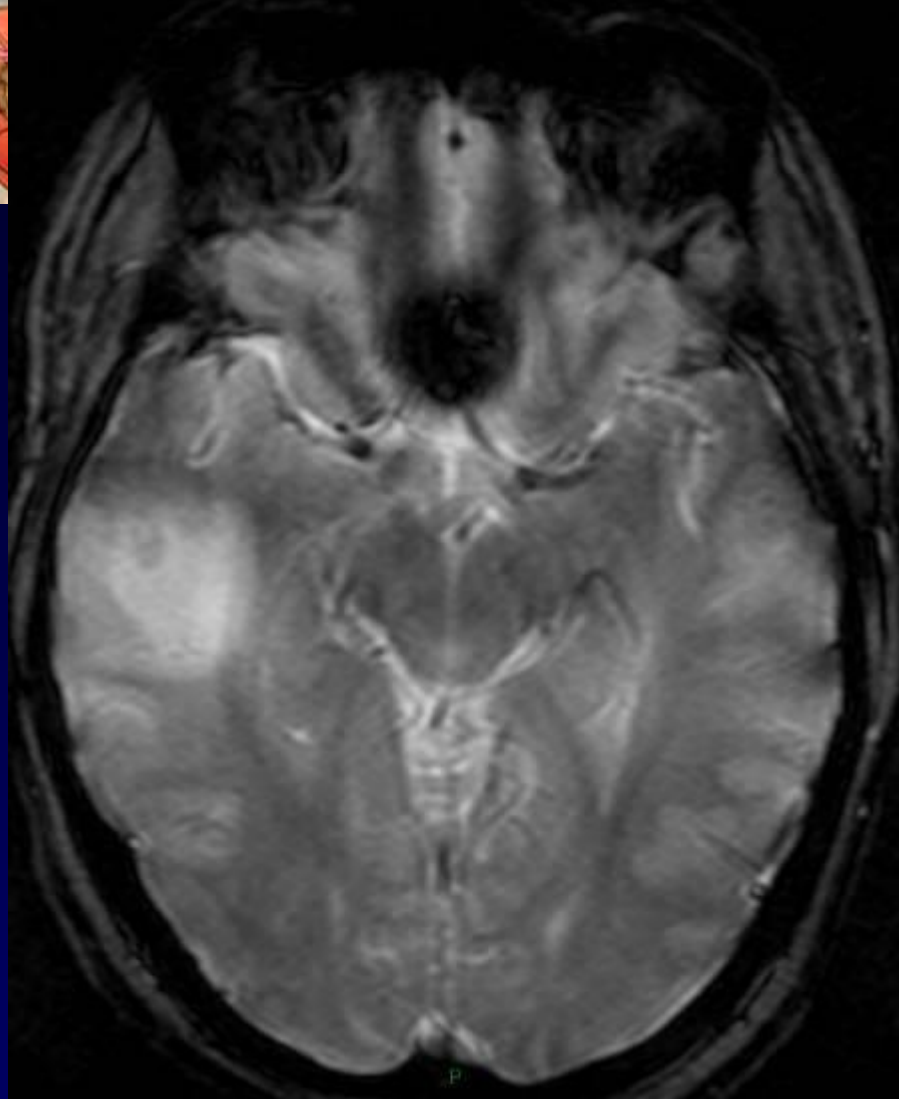

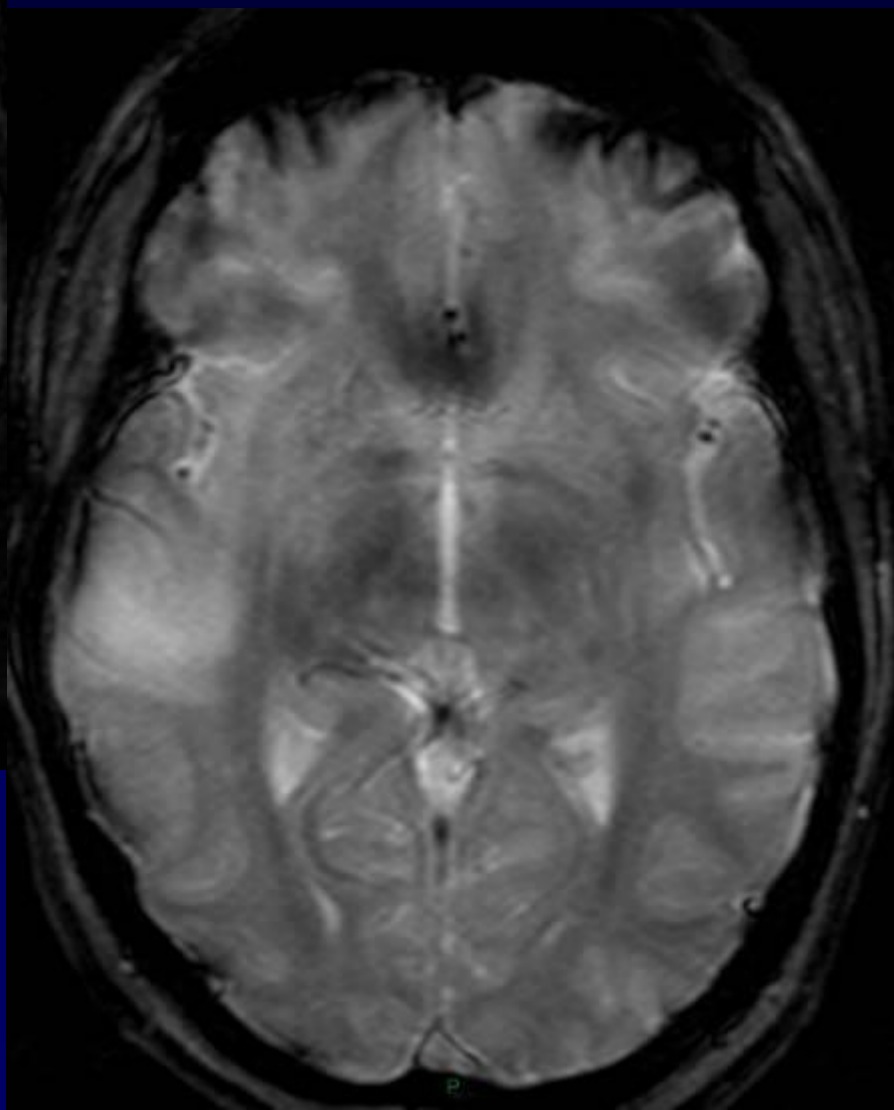

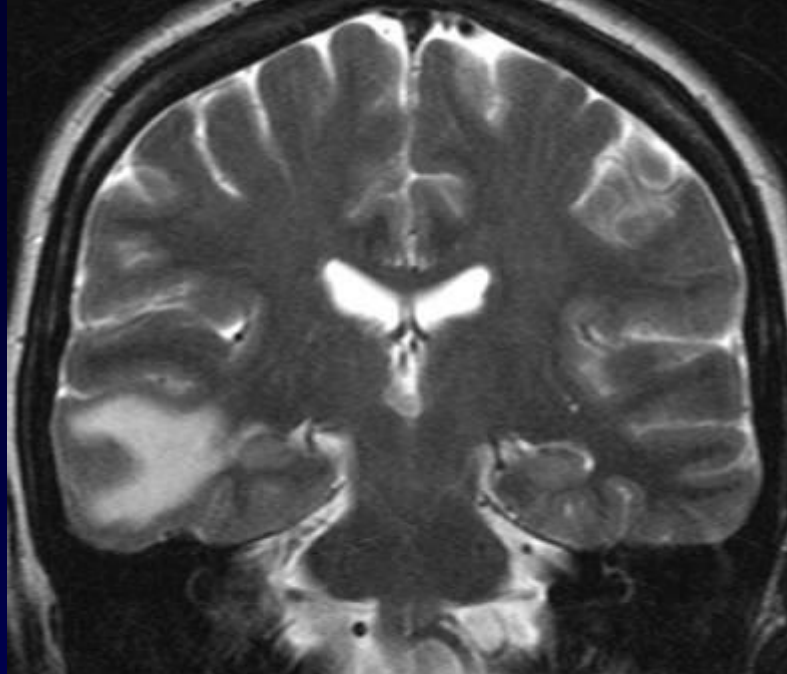

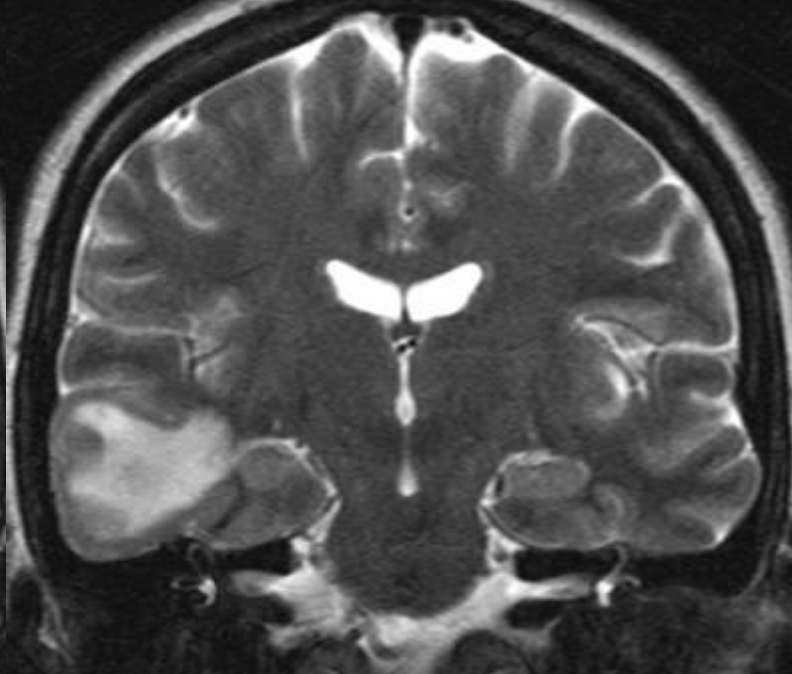

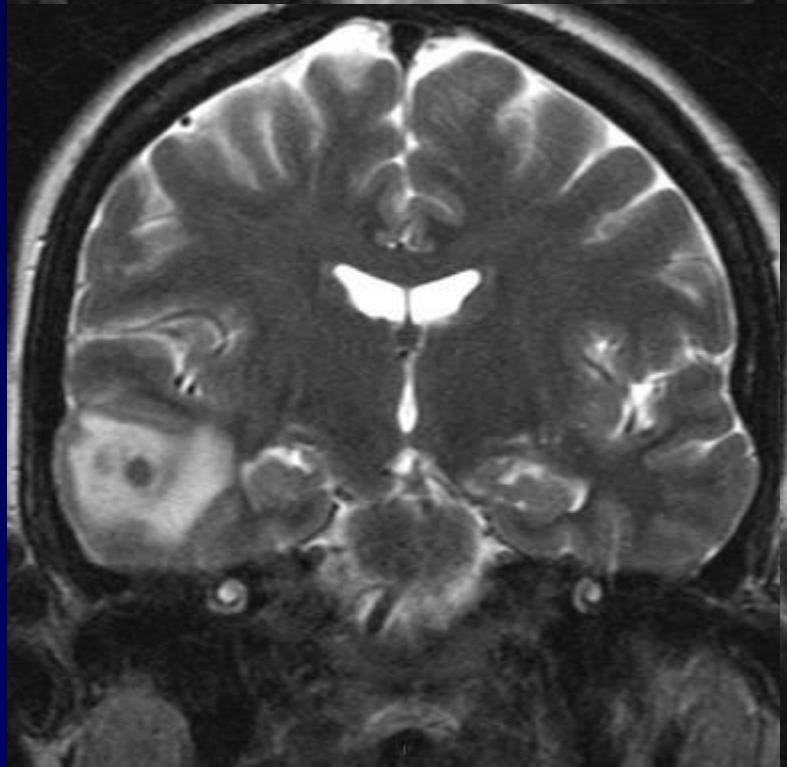

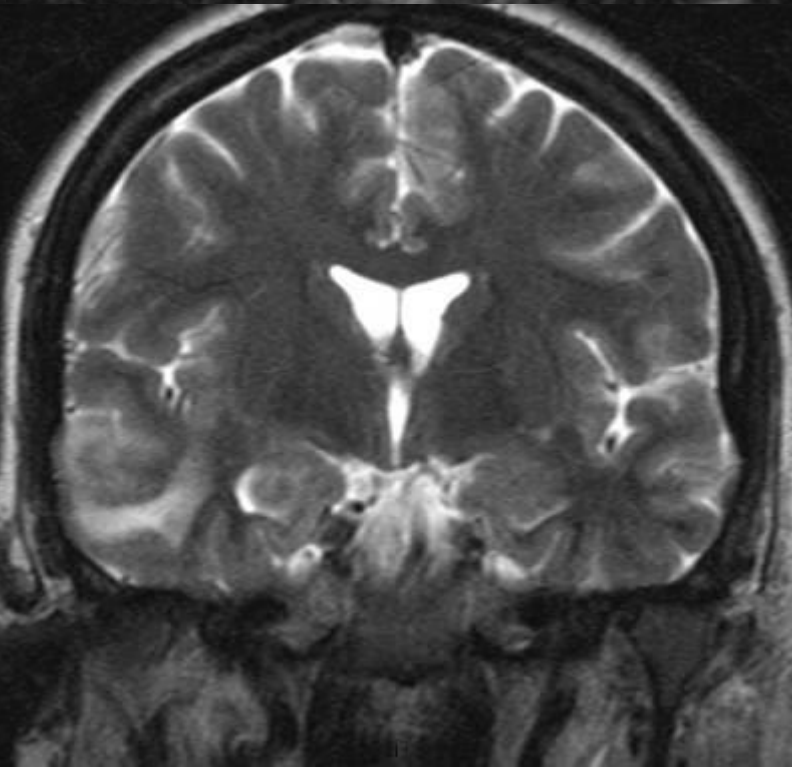

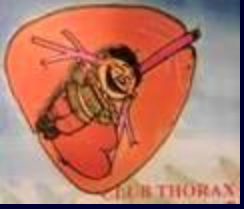

Suite:

- FR / Temperature: normal
- Hypoxémie:
 - $\text{PaO}_2 = 72\text{mmHg}$,
 - $\text{PaCO}_2 = 29\text{mmHg}$
 - $\text{pH} = 7,39$
- Polyglobulie ($\text{Hb} = 14,4\text{g/dL}$ (12g/dl femme enceinte))





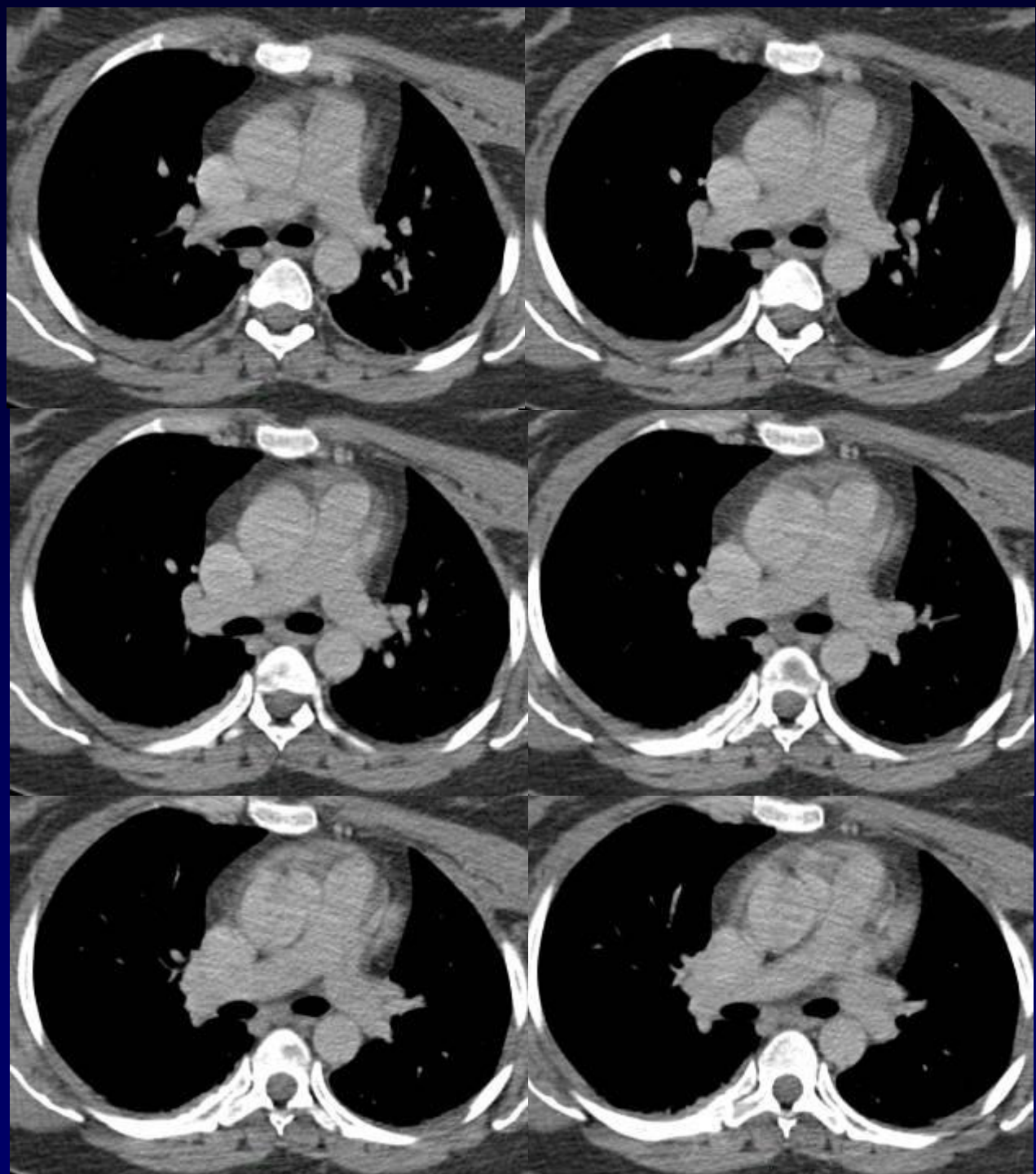

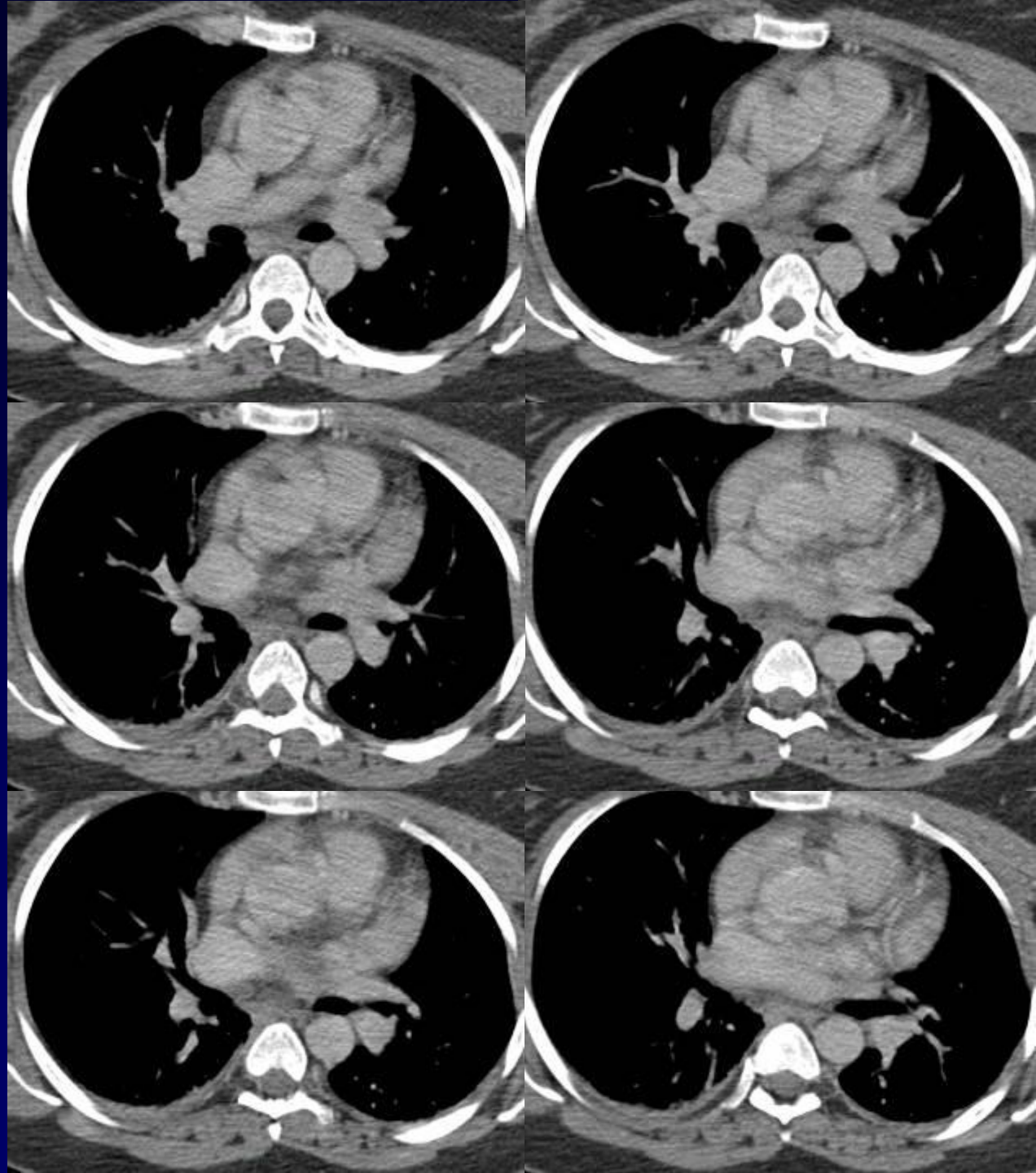

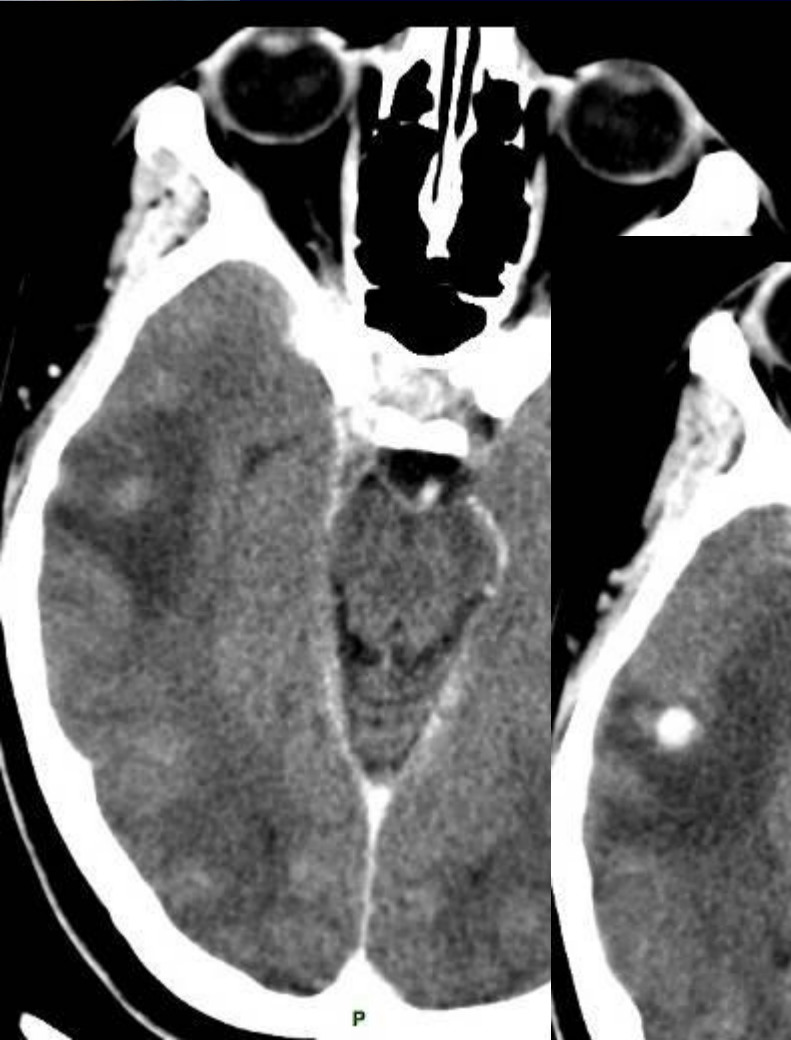

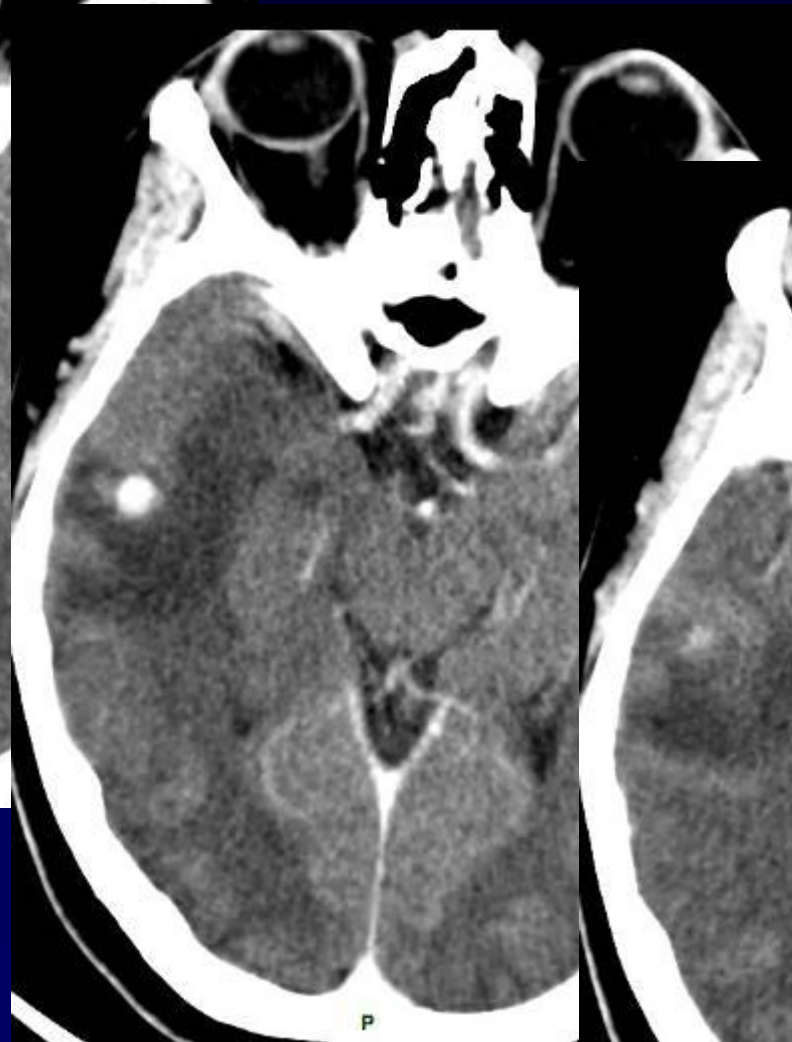

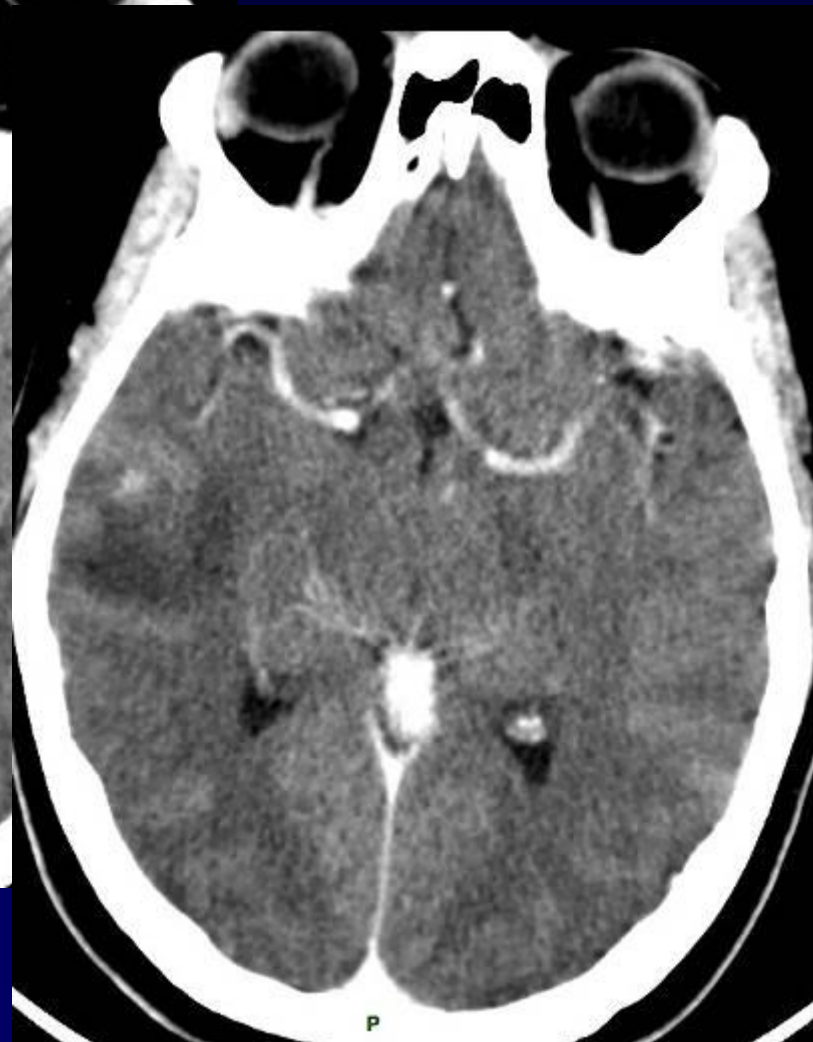

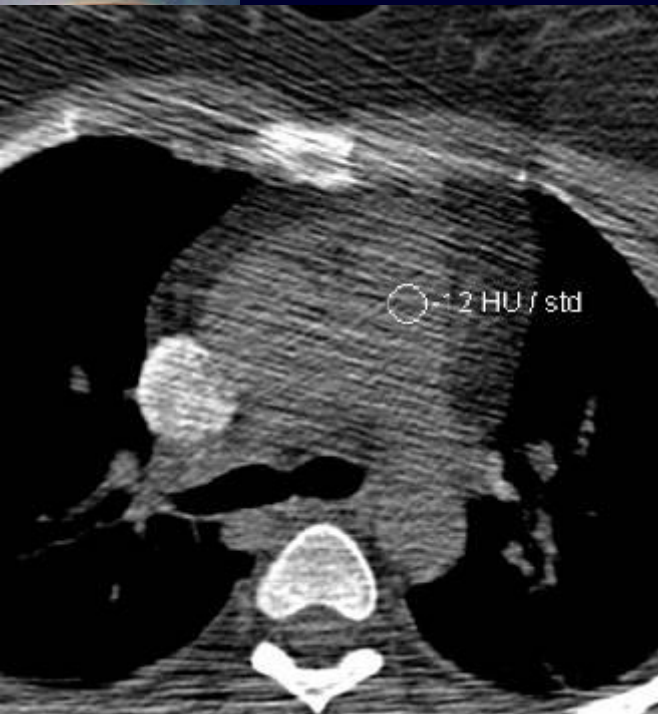

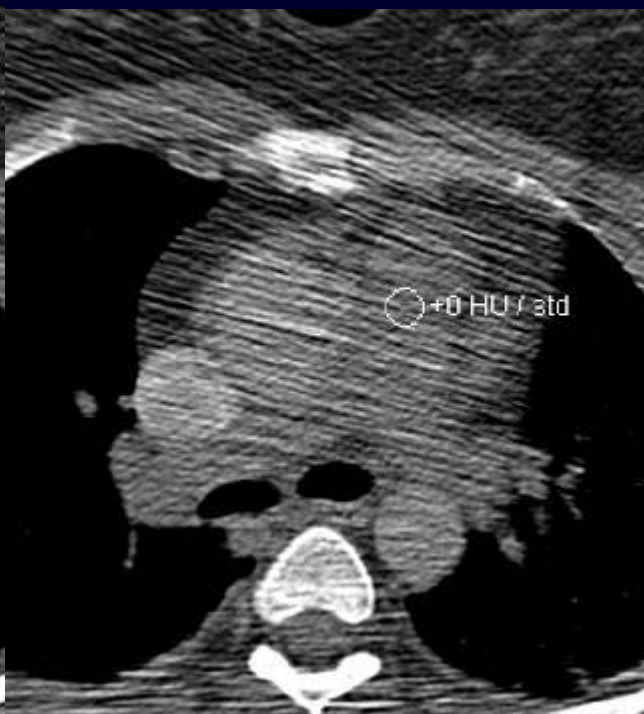

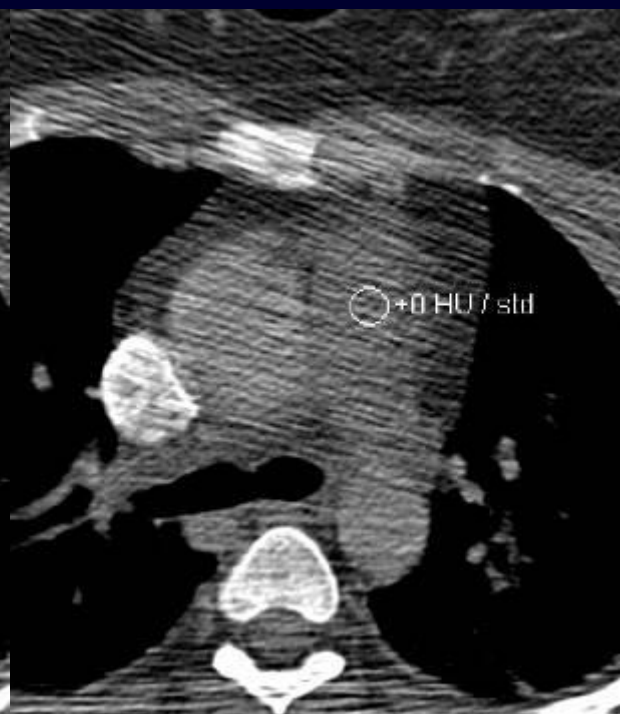

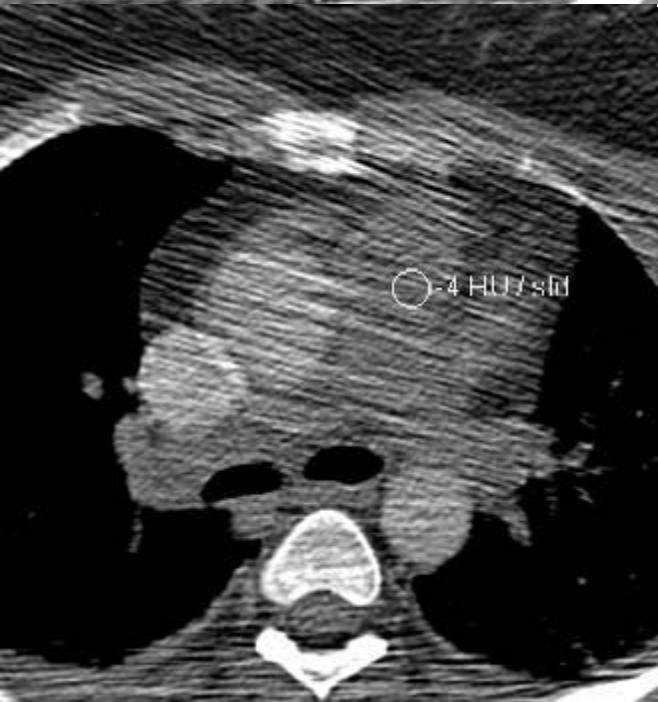

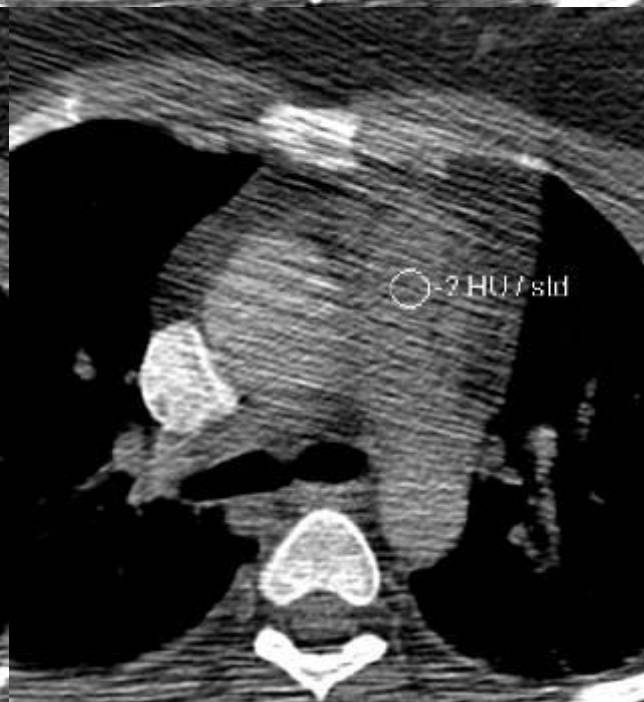

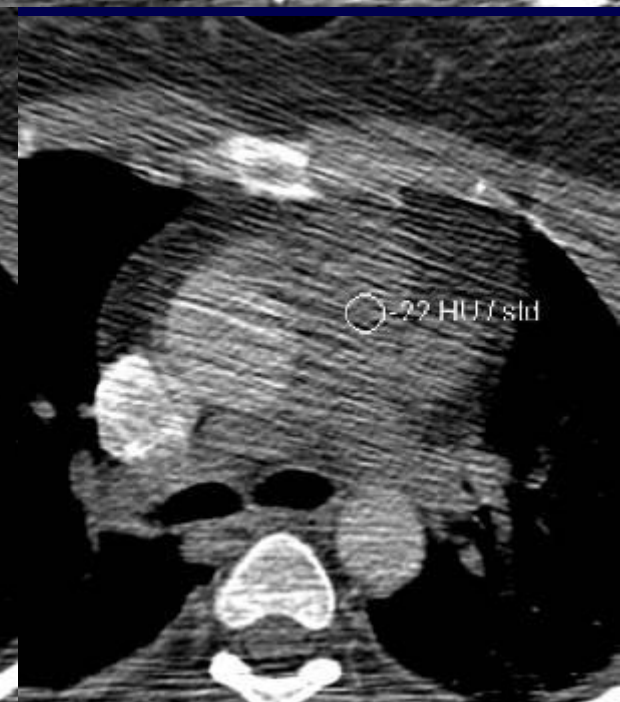

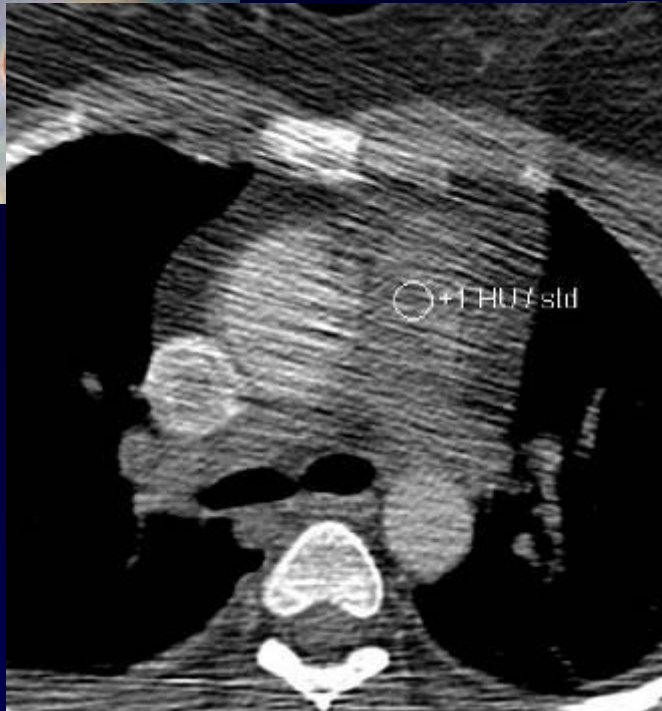

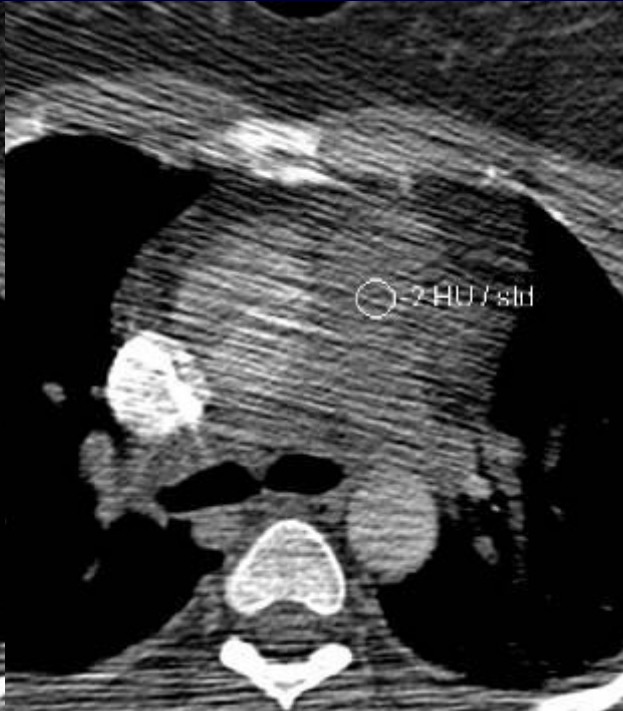

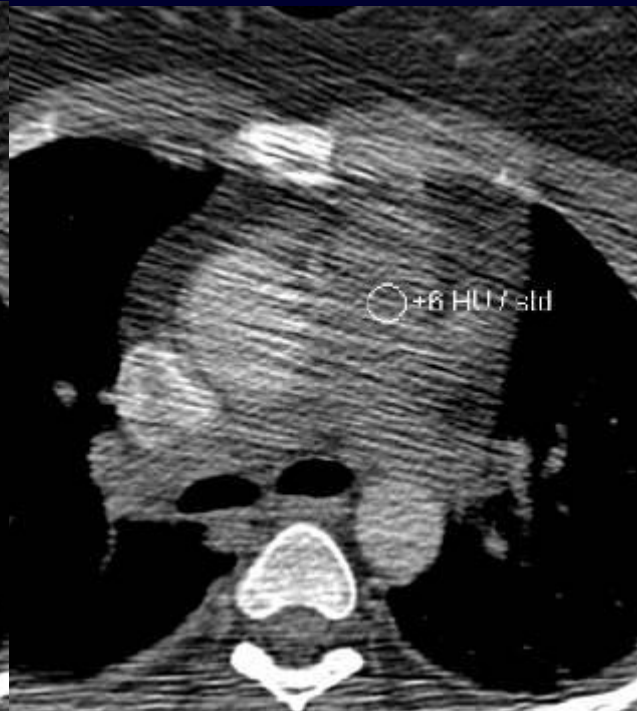

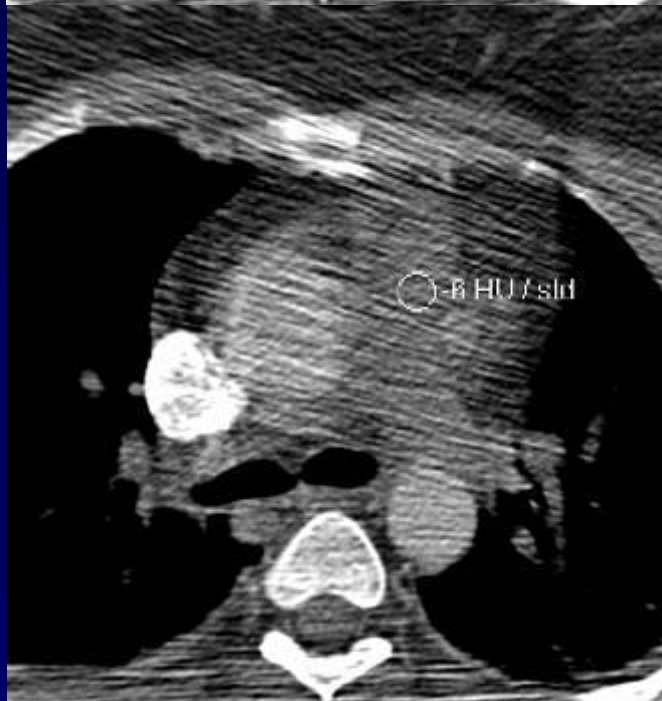

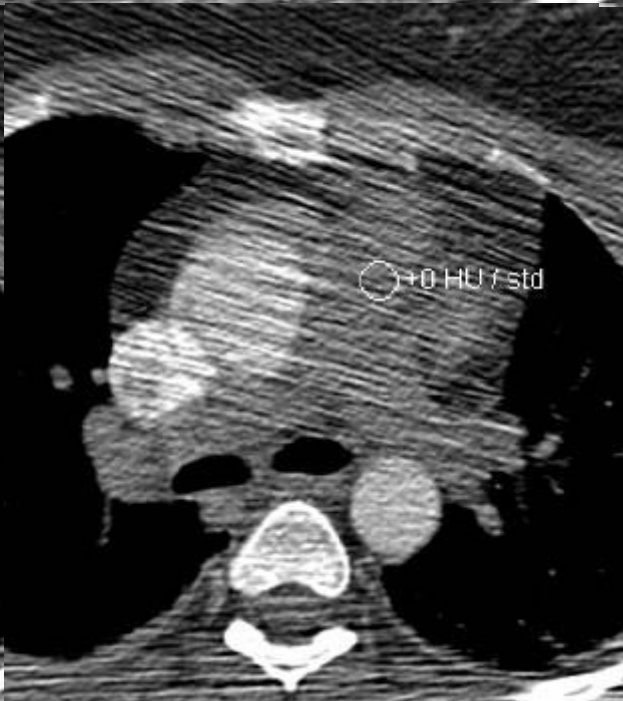

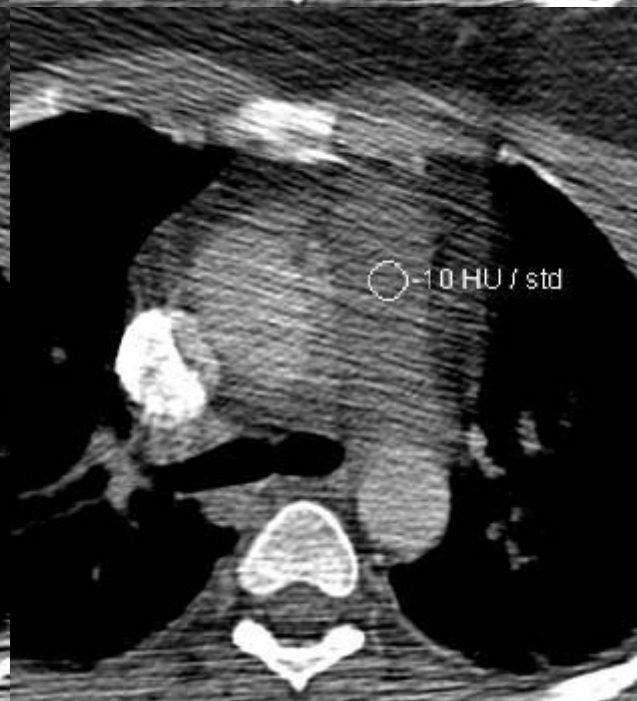

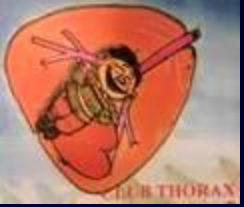

Diagnostic ?





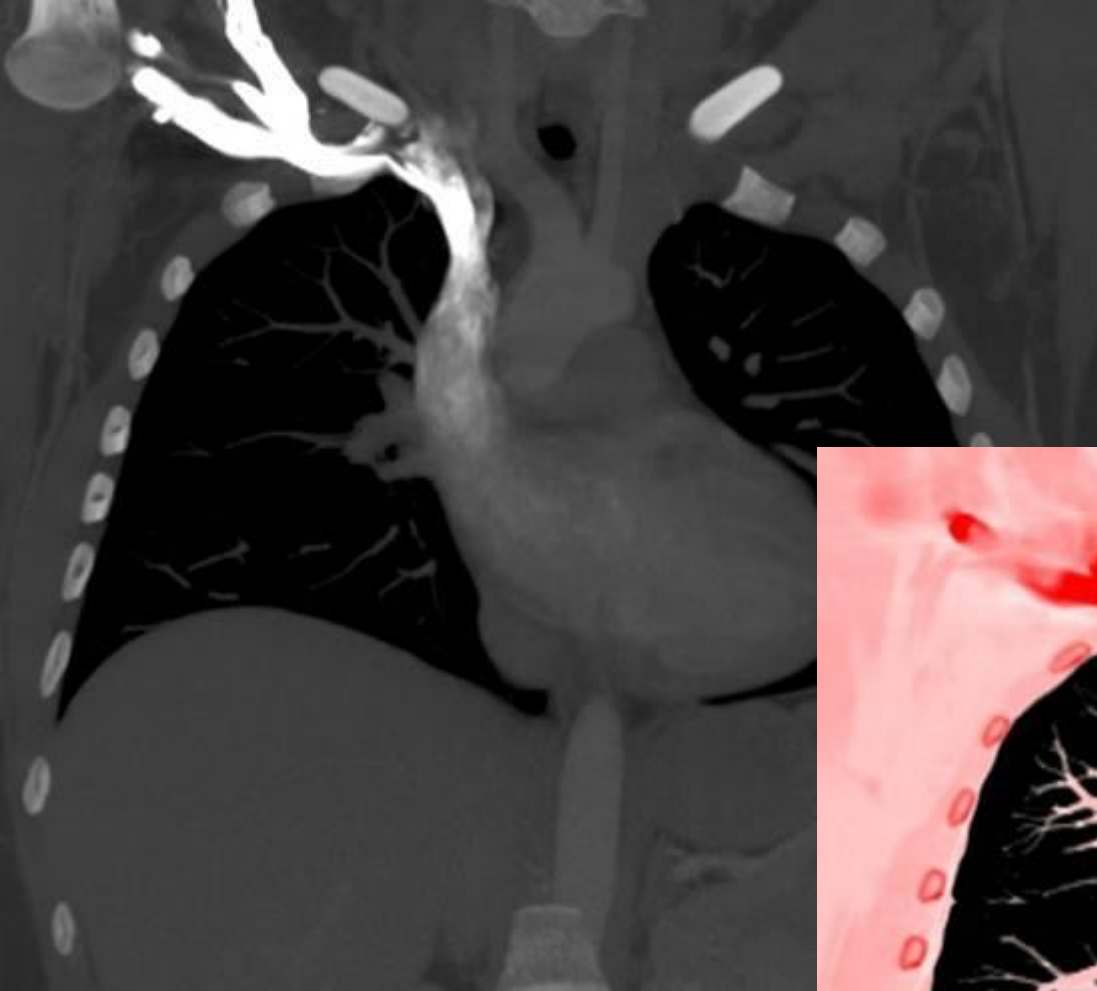

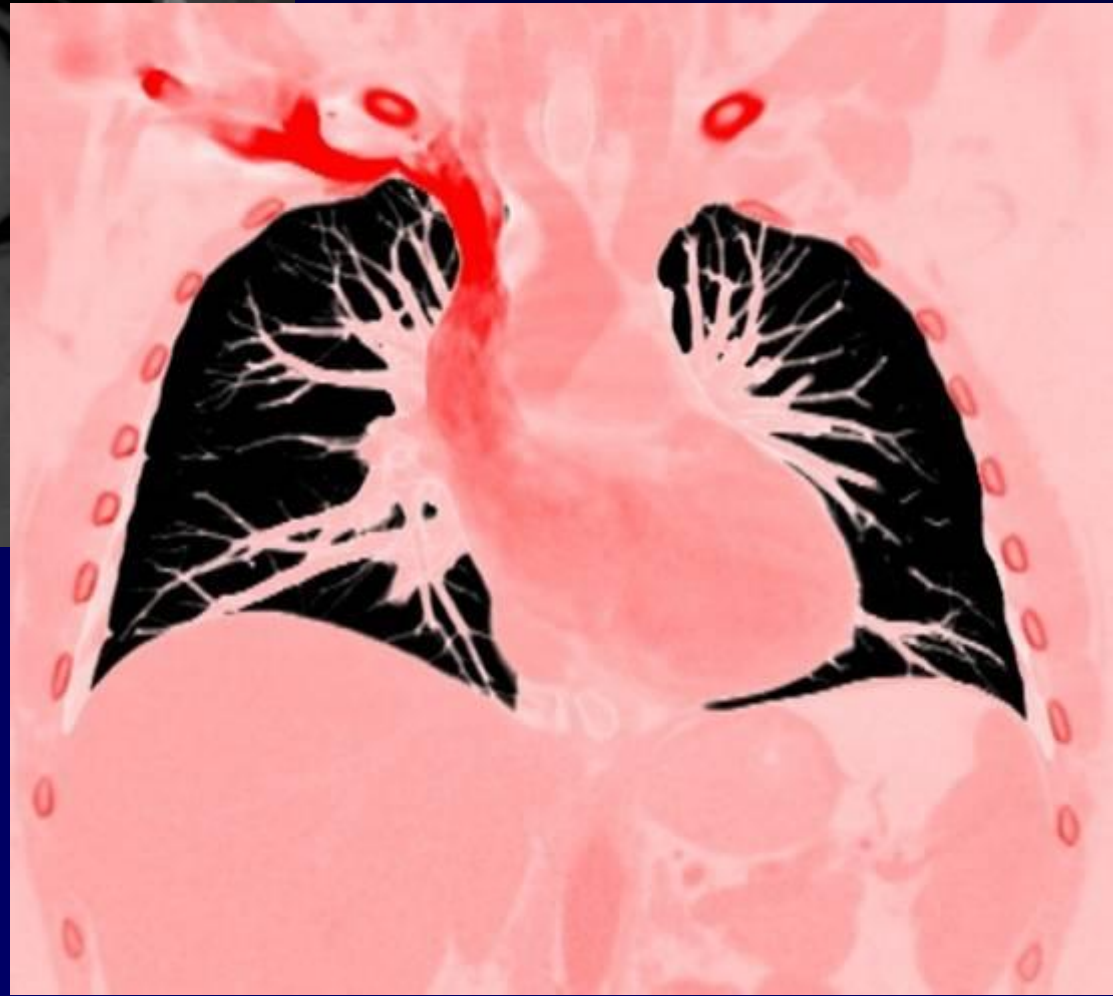

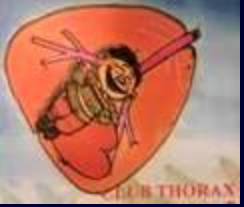

Diagnostic

VCS droite se drainant dans l'atrium
gauche